

Fracture of C5 due to hyperflexion injury.



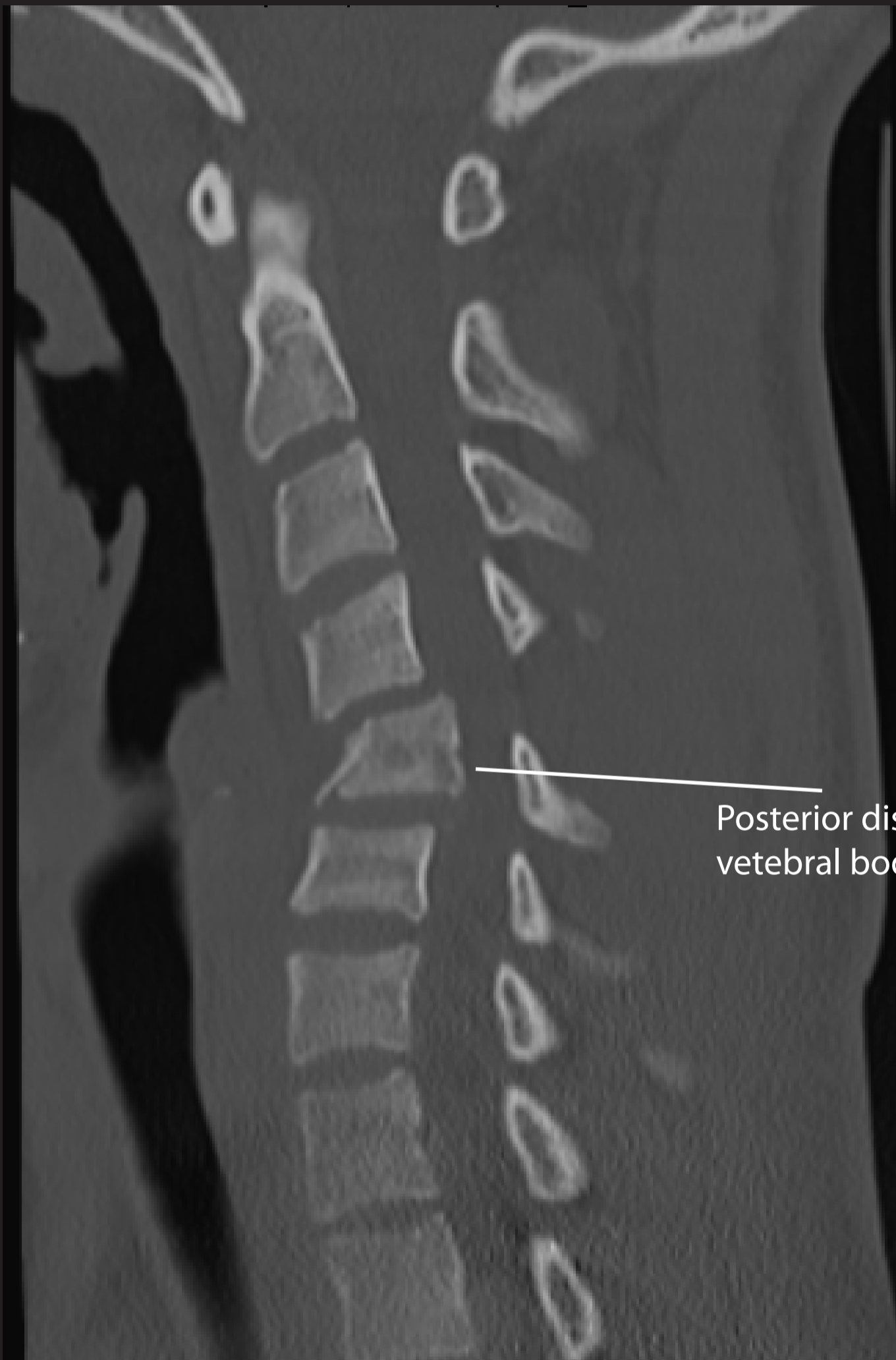

Posterior displacement of C5
vertebral body into spinal canal